

Weaselface
Senior Member



Posts: 710 Threads: 108 Joined: Jun 2015 Reputation: **260**

[attachment=232][attachment=233]

Both gifs have the same anterior advancement — measured by the length of the resulting posterior gap — but in one morph the maxilla is rotated counterclockwise with a corresponding impaction for a proper bite. There's obviously nothing wrong with the jaw in the before-images, but they're just morphs I made to get my bearings.

From the reading I've done there seems to be some aesthetic advantages — if you're a candidate — with a CCW rotation, e.g. improved mandible angle, less resulting mass at the base of the nose, a shorter lower third and a more curled, aesthetic philtrum (?).

Whenever I research my problems I keep bumping into posts by Kyra all over the web, which is understandable given that our issues are (were?) quite similar.

Am I understanding this right? Surgerycels please respond.



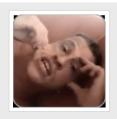

The German Dream Legend

******** ******* ***** ***** *****

Posts: 1,523 Threads: 18 Joined: Jul 2015 Reputation: **140** 07-25-2015, 09:14 PM

http://www.regea.fi/pdf/JohanReyneke.pdf

Please check out these two bimax simulations:

p57 and ongoing

<u>Decay</u>

Is there dignity in living life as an entity?

Born into ruin, we feel withdrawal

Subhumanity is poison

And we are lost without a cure

We are not fit to walk amongst them

Eventually this is something we must accept

The world moves on without us

And only the grave welcomes us with open arms

So pray for your rebirth

Pray for another chance to bloom

While the rats will feed off of our failure

We wither away rotted from the core

Welcome to your new home





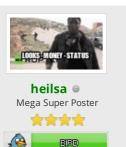

Posts: 3,004 Threads: 98 Joined: Jun 2015 Reputation: **20** 08-15-2015, 06:47 PM

The German Dream Wrote:→

(07-25-2015, 09:14 PM)

http://www.regea.fi/pdf/JohanReyneke.pdf

p57 and ongoing

pics`?

Quote:

This is the story of a man who falls from a 50-storey apartment block. As he falls, he repeats over and over to reassure himself: "So far so good, so far so good, so far so good." But it's not the fall that's important - it's the landing.







Super Poster

Posts: 1,509 Threads: 145 Joined: Aug 2015 Reputation: **65**

Find

08-15-2015, 07:25 PM (This post was last modified: 01-21-2016, 10:30 AM by :=).)

Click to edit



#5



heilsa • Mega Super Poster



Posts: 3,004 Threads: 98 Joined: Jun 2015 Reputation: **20** 08-15-2015, 10:01 PM

can someone post a pic for low iq poster? srs i need visualisation, i need arrow signs and stuff

.....

Quote:

This is the story of a man who falls from a 50-storey apartment block. As he falls, he repeats over and over to reassure himself: "So far so good, so far so good, so far so good." But it's not the fall that's important - it's the landing.







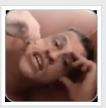

The German Dream

Legend

Posts: 1,523 Threads: 18 Joined: Jul 2015 Reputation: **140** 08-15-2015, 11:40 PM

heilsa Wrote:→

(08-15-2015, 10:01 PM)

can someone post a pic for low iq poster? srs i need visualisation, i need arrow signs and stuff

watch through the document from above, there are pictures afair. If not, its not that hard to imagine wtf heilsa since when you a low iqcel?

ccw: anterior maxilla/mandible up, posterior maxilla/mandible down

Decay

Is there dignity in living life as an entity?
Born into ruin, we feel withdrawal
Subhumanity is poison
And we are lost without a cure
We are not fit to walk amongst them
Eventually this is something we must accept
The world moves on without us
And only the grave welcomes us with open arms
So pray for your rebirth
Pray for another chance to bloom
While the rats will feed off of our failure
We wither away rotted from the core
Welcome to your new home







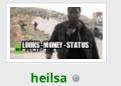

Mega Super Poster



Posts: 3,004 Threads: 98 Joined: Jun 2015 Reputation: **20** 08-15-2015, 11:46 PM

The German Dream Wrote:

(08-15-2015, 11:40 PM)

heilsa Wrote:→

(08-15-2015, 10:01 PM)

can someone post a pic for low iq poster? srs i need visualisation, i need arrow signs and stuff

ccw: anterior maxilla/mandible up, posterior maxilla/mandible down

ah okay thank you

Quote:

This is the story of a man who falls from a 50-storey apartment block. As he falls, he repeats over and over to reassure himself: "So far so good, so far so good, so far so good." But it's not the fall that's important - it's the landing.





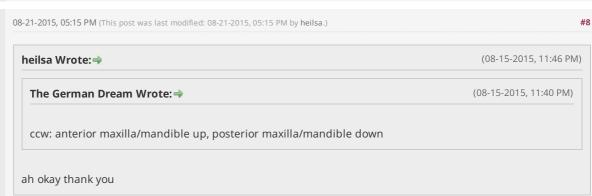

Reply

heilsa Mega Super Poster

Posts: 3,004 Threads: 98 Joined: Jun 2015 Reputation: **20**

examples:

counterlockwise maxillomandibular advancement:

Quote:

Figure 6 - A counterclockwise maxillomandibular advancement (CCW-MMA) is depicted with pre surgery on the left and post surgery on the right. Note in the post surgical photograph the balanced profile without nasal problems associated with S-MMA.

?

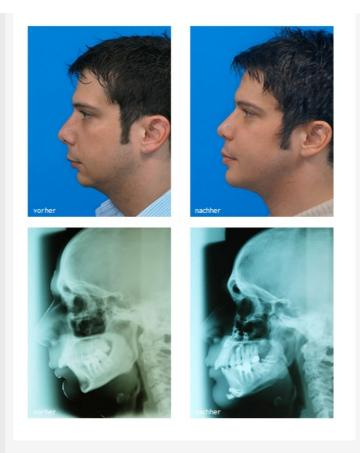

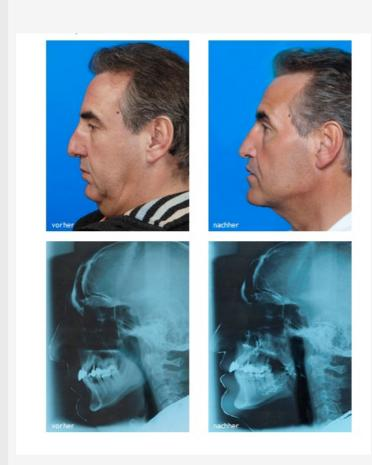

clockwise maxillomandibular advancement:

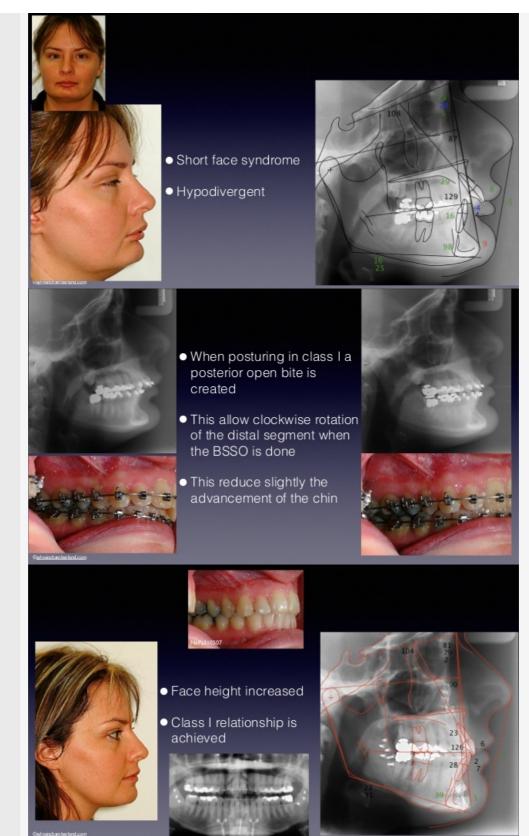

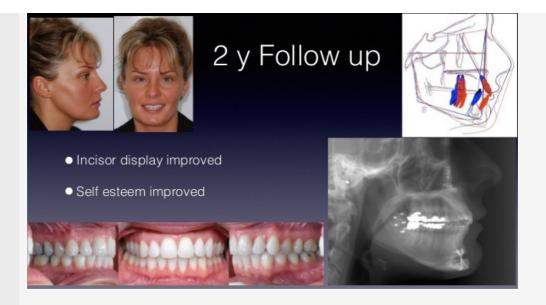









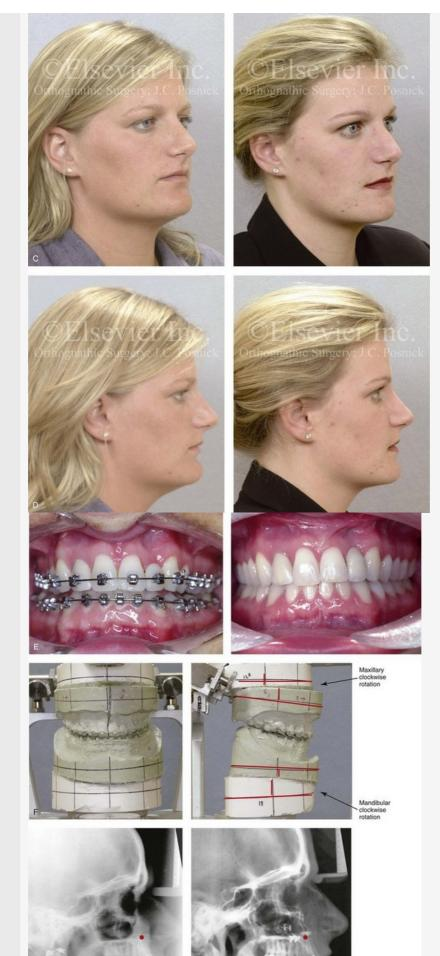





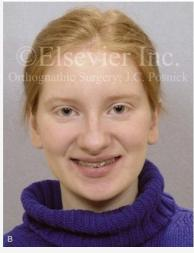

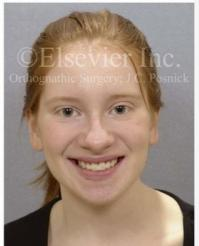

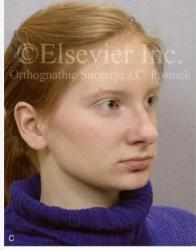

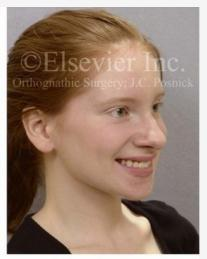

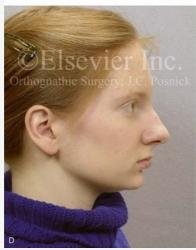

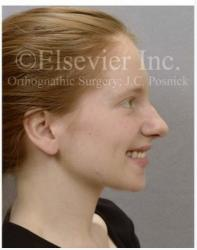

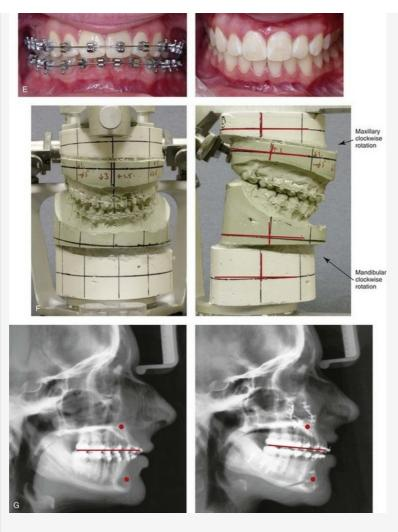













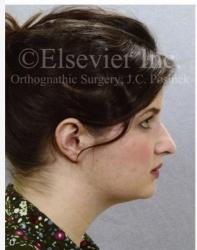

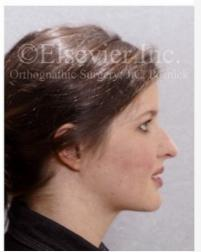



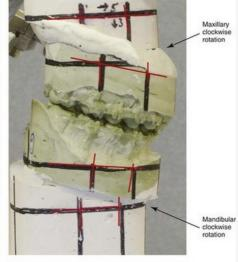

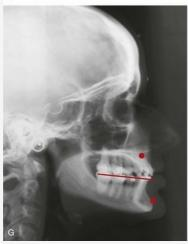

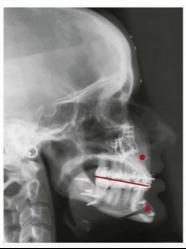



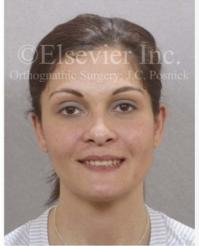





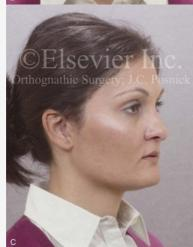

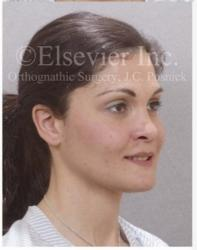

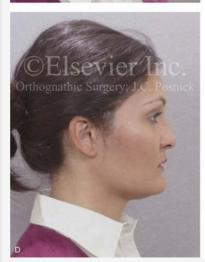

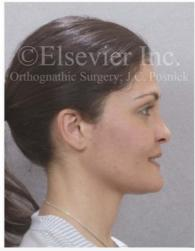

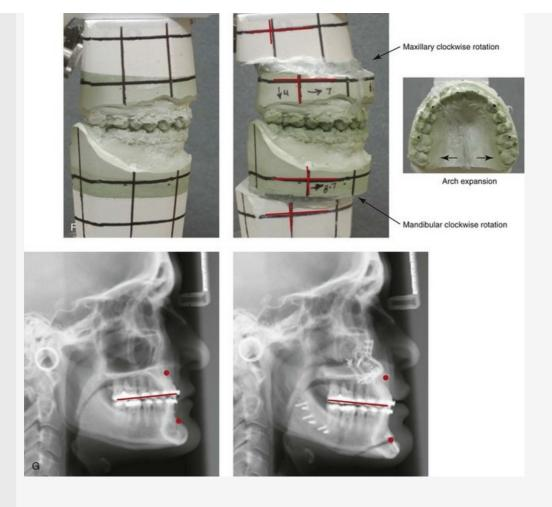

http://pocketdentistry.com/23-short-face...eficiency/

Quote:

This is the story of a man who falls from a 50-storey apartment block. As he falls, he repeats over and over to reassure himself: "So far so good, so far so good, so far so good." But it's not the fall that's important - it's the landing.







#9



Ascension
Banned

Posts: 1,389 Threads: 14 Joined: Aug 2015

Find

08-22-2015, 11:06 PM

you can also google up dr sailor and reverse facelift. he performs on anybody

Reply

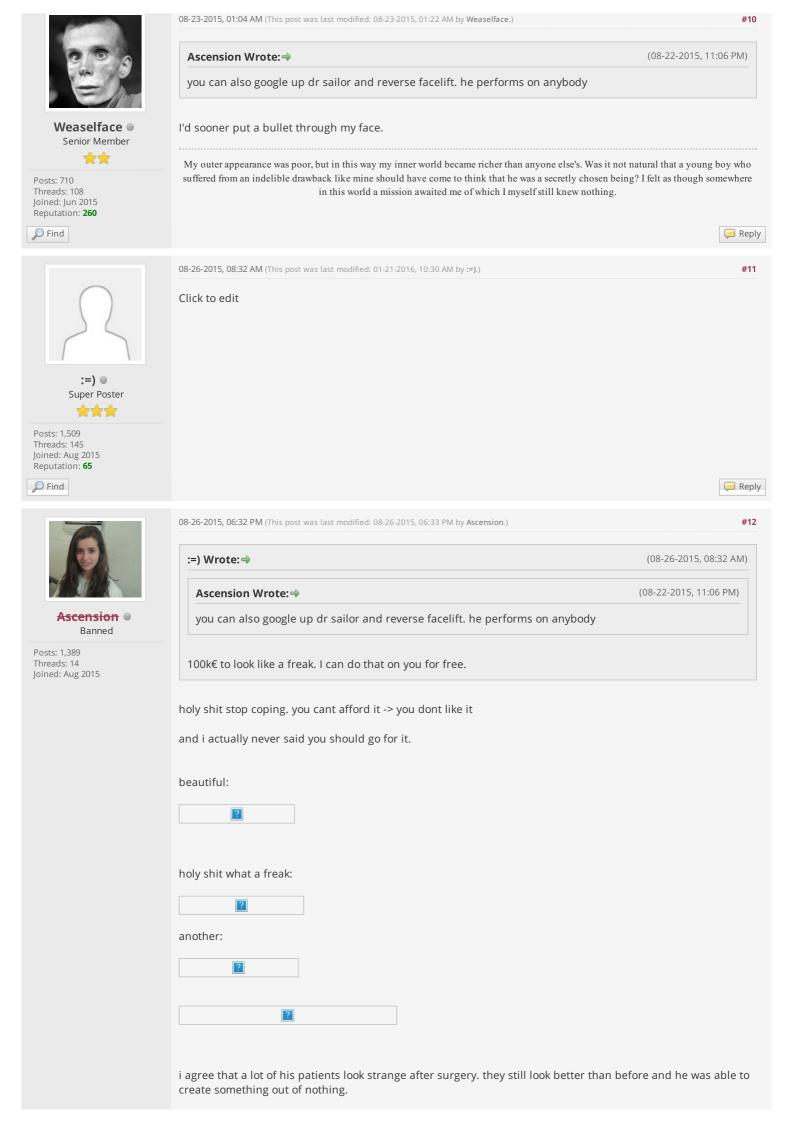









Posts: 59 Threads: 1 Joined: Aug 2015 Reputation: **0** 08-26-2015, 08:37 PM

Ascension Wrote:→

(08-22-2015, 11:06 PM)

you can also google up dr sailor and reverse facelift. he performs on anybody

Lol this guy looks like those goblins from harry potter 📆





?



Life without flared zygos = Suffering



Reply

08-27-2015, 04:50 AM #**1**

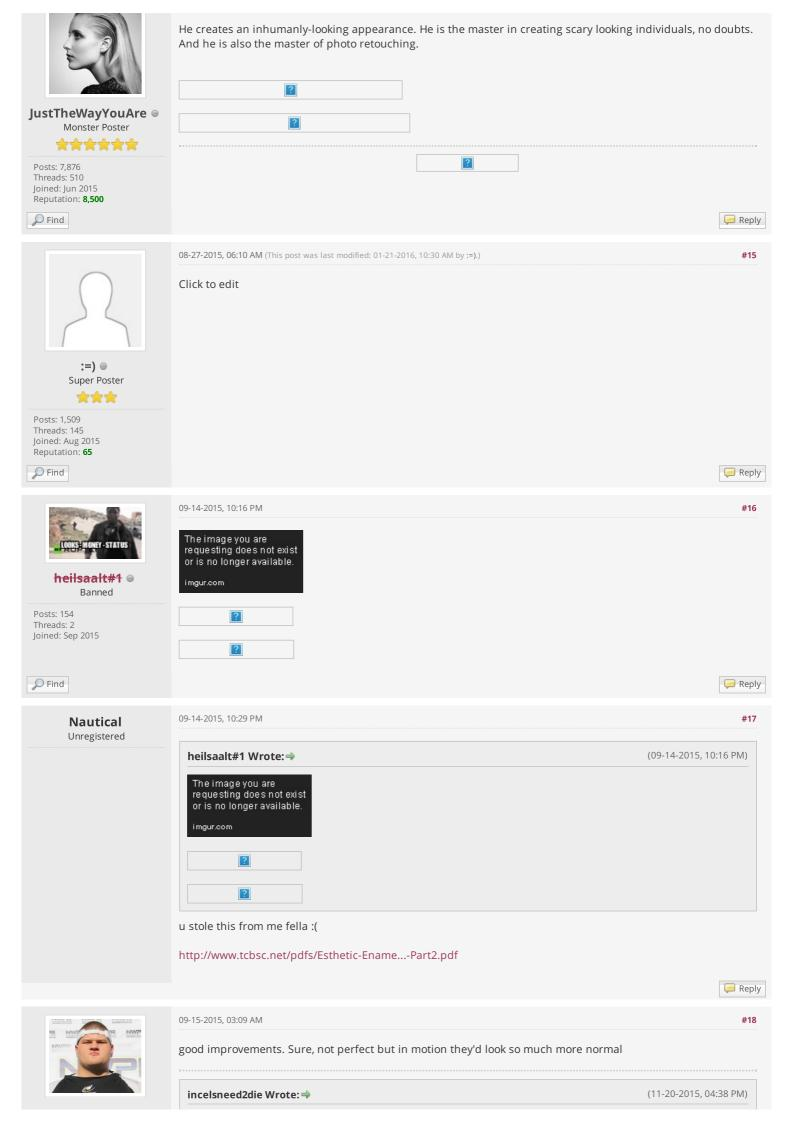

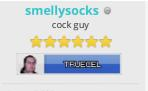

Posts: 7,539 Threads: 245 Joined: Sep 2015 Reputation: **7,800**

Find

You need a huge cock to even get them to remember you as anything but another faceless cuckold.

How does it feel that women remember being screwed by Chad's massive Coke can dong just as much as they remember the birth of their children, graduating college, and unwrapping their puppy on Christmas?

They remember Chad's cock when they're in the nursing home even if they forget the name of their own kids



#19



Posts: 1,155 Threads: 37 Joined: Aug 2015 Reputation: **0**

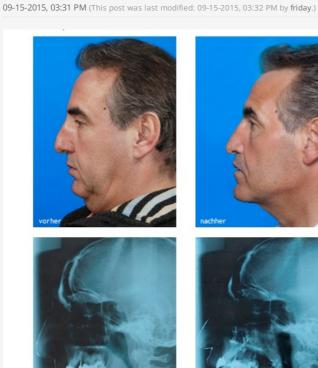

Did this guy have other things done? Lipo? implants? How has his jawline improved so much? In the before he has none, and ater you can even see the jaw angle/ramus near his ear. I think I need this surgery...







09-15-2015, 03:50 PM

friday Wrote:

(09-15-2015, 03:31 PM)

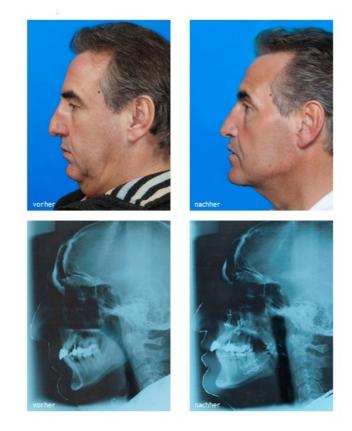

Did this guy have other things done? Lipo? implants? How has his jawline improved so much? In the before he has none, and ater you can even see the jaw angle/ramus near his ear. I think I need this surgery...

Sailer charges an extortionate amount of money for proceedures and he photoshops his before/ afters - confirmed by many forums.



#21

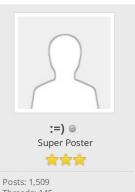

Posts: 1,509 Threads: 145 Joined: Aug 2015 Reputation: **65**



10-17-2015, 06:25 PM (This post was last modified: 01-21-2016, 10:31 AM by :=).)

Click to edit



#22



lolita • Colez Biker Gang

Posts: 1,664 Threads: 118 Joined: Aug 2015 Reputation: **185** 10-18-2015, 04:12 PM

(08-15-2015, 07:25 PM)

:=) Wrote: ->

masculinity casu

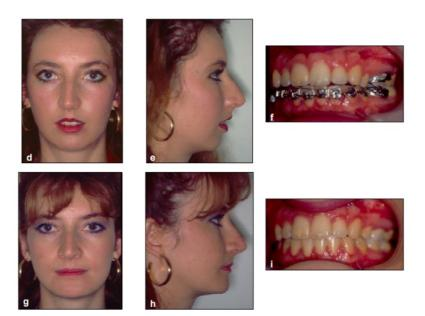

Figure 42. Case 5 C.B. Pre-surgical: frontal view (d) profile view (e) and occlusion (f). Post-operative results: frontal view (g) profile view (h) and occlusion (i).

maybe good news for VME crew.

WTF???

10-18-2015, 04:58 PM

so all they do is align the teeth and viola? no more long mid face?!?!?!?!

I have a retruded chin tbh(it was natty small and it being retruded is worse)
My upper teeth are arched too(slightly) can this surgery be the problem solver?"?!?!?!?!!!!!!!!





#23

Nautical Unregistered

| Iolita Wrote: → (10-18-2015, 04:12 PM) | (10-18-2015, 07:25 PM) | (1

Figure 42. Case 5 C.B. Pre-surgical: frontal view (d) profile view (e) and occlusion (f). Post-operative results: frontal view (g) profile view (h) and occlusion (i).

maybe good news for VME crew.

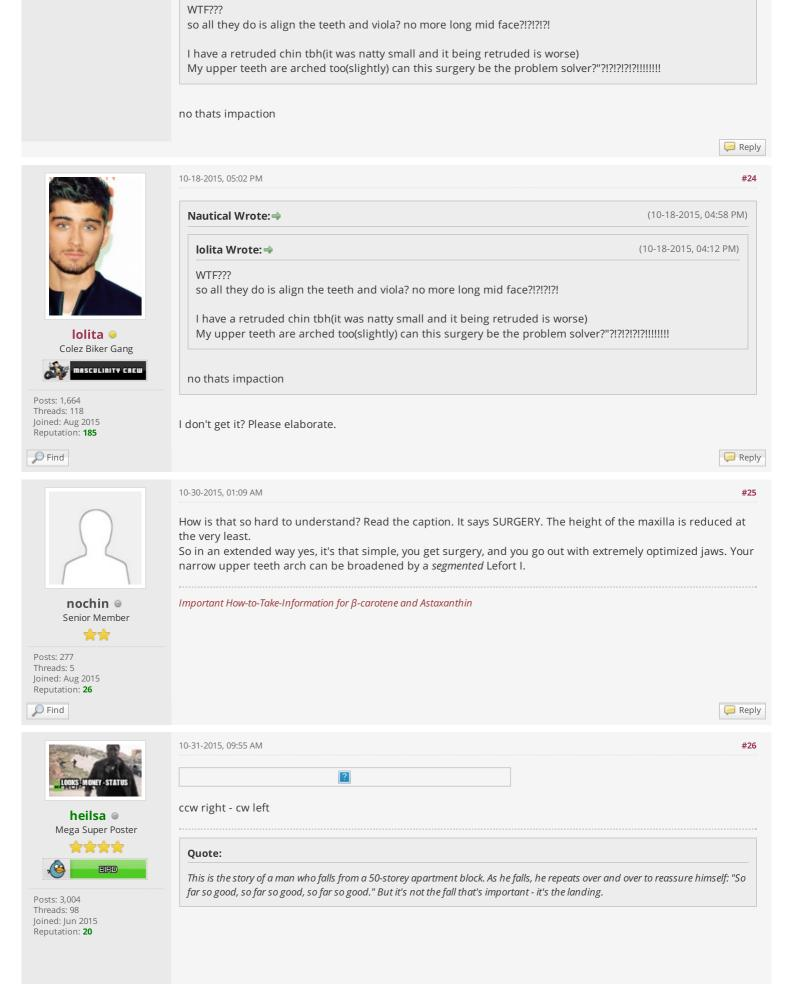







#27

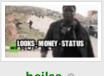

heilsa 🏻 Mega Super Poster



Posts: 3,004 Threads: 98 Joined: Jun 2015 Reputation: **20**

ccw is actually left and cw right - can you edit this @MistGeburt3000

Quote:

11-17-2015, 08:57 PM

This is the story of a man who falls from a 50-storey apartment block. As he falls, he repeats over and over to reassure himself: "So far so good, so far so good, so far so good." But it's not the fall that's important - it's the landing.





#28



PRYGOD Senior Member



Posts: 873 Threads: 149 Joined: Dec 2015 Reputation: 140

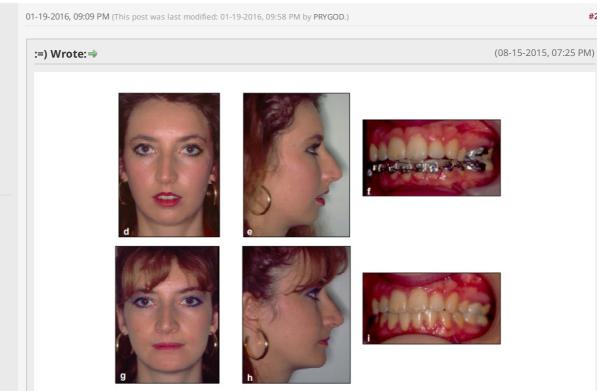

Figure 42. Case 5 C.B. Pre-surgical: frontal view (d) profile view (e) and occlusion (f). Post-operative results: frontal view (g) profile view (h) and occlusion (i).

maybe good news for VME crew.

Legit. this is what I'm getting except my maxilla is also slightly retruded.

the way impaction works is that the **bone behind the sof ttissue** (**skin**) is grown too vertically for the amount of soft tissue there. that's why you kind of see this hollowness in the cheek region in the before picture. this hollowness is there because the **soft tissue** is being stretched out(down) by the extra vertically grown bone behind it. in a lefort 1 impaction, the bottom portion of the maxilla is detached from the skull and a **slither of bone** is removed and the surgeon can either rotate CCW or keep the plane in which the teeth rest at, depending on the soft tissue profile of the patient. this extra vertical bone growth in the maxilla is also why she cannot close her lips at rest before (wthiout straining which would also affect chin aesthetics). in addition, removing a sliver of the maxilla will also affect the aesthetics of the lower jaw; when the maxilla rises, so do the teeth attached to it. This alleviates "long face syndrome" (where the lower jaw is locked in a clockwise rotation by the teeth because of the extra downward growth in the maxilla) by letting the lower jaw auto rotate in to a higher and more forward position (by meeting into a new higher position of the teeth in the maxilla). overall, you can see in the before and after that its as if her whole bottom third rotated counterclockwise, up and forward.

<u>tldr</u>: bone = hand soft tissue/skin = glove

hand fits into glove badly because it is too big/small. impaction makes sure the proportions of the hand are adjusted so that it is the perfect fit for the glove

source: contemporary oral & maxillofacial surgery by james r hupp and Myron r tucker



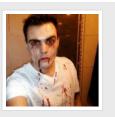

TheSwoonDiveInn

Member

 \star

Posts: 69 Threads: 2 Joined: Dec 2015 Reputation: **20**

Find

01-20-2016, 01:09 AM

Reply #29

Wow, from a facial structure point of view.....these results are amazing....I mean....I personally wouldnt do it because I'm not loaded with money and I don't really need it; but it's creating such a good look and foundation....Tbh though...most people could achieve the same result with just sliding genio...there is always an exception though.....I'm actually kinda curious....what really is shocking me is that all these people....look at their cheeks in the before and after photos, the have significant reduction of how much their cheeks pop out when they smile....makes them look so much better....and that part of the cheek is the upper part that can't be removed by surgery....as far as I know??



#30



PRYGOD

Senior Member



Posts: 873 Threads: 149 Joined: Dec 2015 Reputation: **140** 01-20-2016, 01:20 AM (This post was last modified: 01-20-2016, 02:11 AM by PRYGOD.)

TheSwoonDiveInn Wrote:

(01-20-2016, 01:09 AM)

Wow, from a facial structure point of view.....these results are amazing....I mean....I personally wouldnt do it because I'm not loaded with money and I don't really need it; but it's creating such a good look and foundation....Tbh though...most people could achieve the same result with just sliding genio...there is always an exception though......I'm actually kinda curious....what really is shocking me is that all these people....look at their cheeks in the before and after photos, the have significant reduction of how much their cheeks pop out when they smile...makes them look so much better....and that part of the cheek is the upper part that can't be removed by surgery....as far as I know??

it depends on your facial structure and midface length, but you're seeing this because people with shorter midfaces(more forward grown) tend to have a maxilla that fits in between the cheekbones. this picture of david gandy is a good way to explain this if it is hard for you to visualize what I'm saying:



the **bottom blue lines** is where gandys cheekbones end, and the red lines illustrate roughly where his maxilla sits. since his maxilla fits "inbetween" his cheekbones it <u>stretches the skin in the green part</u> forward, given that the maxilla is not retruded and forward grown and sits at a high angle. the good news is

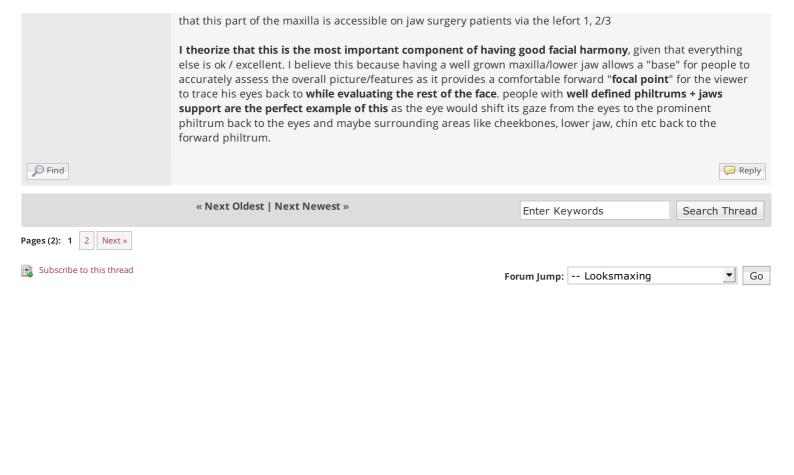

Contact Us Lookism.net Return to Top Lite (Archive) Mode RSS Syndication

Powered By MyBB, © 2002-2017 MyBB Group.

Current time: 05-19-2017, 06:53 AM